ISSN: 2322 - 0902 (P) ISSN: 2322 - 0910 (O)



#### **Review Article**

# A SCIENTIFIC REVIEW OF MOOLAM (ANO RECTAL DISEASES)-YUGI'S VERSION

# A.Aishwarya<sup>1\*</sup>, T.Lakshmi Kantham<sup>2</sup>, K.Manikavasakam<sup>3</sup>, V.Banumathi<sup>4</sup>

\*¹PG Scholar, ² Lecturer, ³Head of the Department, Department of Maruthuvam, National Institute of Siddha, Tambaram Sanatoruim, Chennai, Tamil Nadu

<sup>4</sup>Director, National Institute of Siddha, Tambaram Sanatoruim, Chennai, Tamil Nadu

#### **ABSTRACT**

Worldwide, the overall prevalence of an ano rectal disease in the general population is estimated to be 4.4%. The faulty dietary pattern and life style, hereditary factors are important etiological factors of this disease. As per saint Yugi Moolam is classified as 21 types based on clinical symptoms and size, shape, colour of the pile mass which includes some of the ano-rectal diseases. The diet and deeds which influences the vital humors *Vatham* (Intestinal peristaltic movement) and Pitham (metabolism and absorption) of food stuffs are said to be major causative factors of this disease. As per Yugi's version the following ano rectal diseases under *Moola noi* have been categorized as, Neer moolam (Inflammatory bowel disease), Aazhi moolam (strangulated haemorrhoids), Sittru moolam (adenomatous colorectal polyps), Varal moolam (colorectal nonneoplastic polyps), Seezh moolam (kaposis sarcoma), Silaethuma moolam (anal warts condyloma), Thondha moolam (rectal cancer), Vinai moolam (irritable bowel syndrome), Powthira moolam (anal fistula), Kutha moolam (rectal prolapse), Ratha moolam (internal haemorrhoids 1st degree bleeding piles), Mega moolam (gonococcal proctitis), Vaatha moolam (interno-external hemorrhoids), Pitha moolam (prolapsed haemorrhoids), Surukku moolam (anal stenosis), Mulai moolam (sentinel pile), Savvu moolam (perianal tuberclosis). This paper focuses the scientific basis of etiology and classification of *Moolam* by saint Yugi.

**KEYWORDS:** Ano rectal disease, Haemorrhoids, Moolam, Siddha, Yugi.

#### INTRODUCTION

Siddha system is well founded under the principles of nature and its elements. prevention and treatment are the basic aim of the Siddha system of medicine. Siddha insists to lead a healthy life both physically and mentally. They classified the disease on the basis of Thiridhosa theory. Saint Agasthiyar identified 4448 diseases and one among them is Eruvai Mulainoi. Saint Yuai classified Moolanoi into 21 types. Moolam in Siddha means the area Moolathram or root. Moolatharam has been given maximum important in Siddha system as it is energy producing centre of the body (Kundalini). If the early stage is not being taken care of it may lead to complications and need to be corrected with surgery. "Anilapithathondhamalathumoolamvaraathu" (Anilam-vaatham, Pitha-pitham)-As per saint Theraiyar derangement of Vatham and Pitha humor due to lifestyle changes diet and deeds resulting Moolam.

The main *Vatha* humor and *Pitha* humor get affected cause in *Moolanoi* (Haemorrhoids). In *Moolanoi*, increased *Keelvaikanal* stimulates *Vatha humor* these totally stimulate *Pithahumor*, constipation develops due to effects of *Keevaikanal*. So the symptoms like loss of appetite, emaciation, mental depression, decreased body fluids and blood volume are developed.

#### **METHODOLOGY**

The literature cited here principally extracted from the *Yugivaithyasidhamani*. For the understanding and validation of the correlated information reputed journals and databases were referred. After the methodological collection of the above information data were correlated with the current scenario and conclusions were arrived. Then a comprehensive review was made.

#### **OBSERVATION**

## ETIOLOGY-According to Yugivathiya chindhamai<sup>1</sup>

Thathaiyang mathiga maang kuliri naalum Thariyatha thavazhchiyaar kirandhi yaalum Puthayaam porunthaa ushnathaalum Punarchi yaayi kobathaar salippinaau Kaththayaam vegukaamam vendalaalum Kadinamam mupplaum kaarathaalum Mothayaam veguthanagal ponathalum Moolam vanthu munaiyum thaanay.

The poem describes the etiology of *Moolam*, these are

- 1. Exposure to excessive heat and excessive cold
- 2. Anger and frustration
- 3. Anxiety and depression increased sexual desire
- 4. Heavy intake of salt and pungent food

These are all Vitiates *Abanavayu* (*Vatha* humor)

Sanippana mooaththin pevaray thennil Samarasamam neermoolang sendu mooam Munipana mulaimoolang sittru moolam Moork kamam varal moolam rathamoolamThinipana seemoola maazhi moolam Thiniyana thamaraga mamoolath thodu Vanipana vathamodu pithamoolam Vagaiyaana setumathin moola mae. Vagaiyagundh thondhamaa moolathodu Valarkindra vinaimoolam mega moolam

Pagaiyaagum powthira mamoolamodu kuthaya moolam

Pugaiyaagum puramoolang surukku moolam

Porugundra savvagu moolathodu

Thugaiyaagu moolandhaani rubath thondrum

Sootchamaa yithinudaiya surubang kaelay.

Above poem as per saint Yugi *moolam* is classified as 21 types based on clinical symptoms and pile mass size, shape colour which includes some of the ano-rectal diseases. They are

1. Neer moolam	11. Pitha moolam
2. Sendu moolam	12. Kaba moolam
3. Mulai moolam	13. Thondha moolam
4. Sittru moolam	14. Vinai moolam
5. Varal moolam	15. Mega moolam
6. Seezh moolam	16. Powthira moolam
7. Ratha moolam	17. Kiraandhi moolam
8.	18. Kudha moolam
9. Thamaraga moolam	19. Pura moolam
10. Vatha moolam	20. Surukku moolam
	21. Savvu moolam

#### Interpretation

## 1. Neer Moolam (Figure 1)

Surupangkael thoppulilay miga valithu Surundumay keezhvayitrai porumi kondu Varupanakael maamvarandu vaai neeruroom Vaayvuthaan pirigaiyilay nuraipor kaanum Thurungkael pidavaithanir roivu maagum Surukkaga malamvaruthal polirukum Nirupangkael adikadikku neerai pogum Nilaiyaana neermoolam ninaivaaip paaray

- Abdominal pain
- Abdominal distension
- The stools will dry up
- Excessive salivary secretion
- Frothy discharge during flatus

# **Inflammatory Bowel Disease**

IBD - Colon

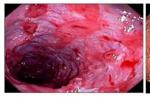

Crohn Disease

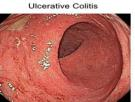

- Abdominal pain
- Abdominal discomfort
- Tenesmes, pellety stools
- Diahrrhoea with mucus
- Oral ulceration<sup>2</sup>

## 2. Sendu Moolam (Figure 2)

Ninaivaaga karunaiyida mulaiyay pola Nimirnth ezhunthu naalmondru nirpamaagi Kanavaagak kandriyay miga vaikkum Kaarandhaan pottavudan kalaiyaayi veezhum Inavaaga raththamodu thaneer kaanum Irugiyay maanththee yumirai chaaagum Thinavaaga vasanaththai surukki koollum Seya sendu mooolathin riramai thaanay.

- Pile mass is like base scape of elephant foot yam
- There will be pain on three days from occurrence of pile mass
- Patient will get rid of the mass after application of *Kaaram*
- Bloody and watery discharge
- Constipation, Anal stricture

#### Thrombosed External Hemorrhoids

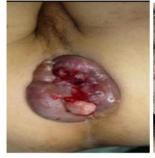



- Patients present with acute pain.
- Surgical excision is indicated for symptomatic thrombosed external hemorrhoids within 48 to 72 hours of pain onset<sup>3</sup>
- Constipation
- the clot may erode through the skin and discharge itself. <sup>4</sup>

## 3. Mulai Moolam (Figure 3)

Thiramaga vaasanathir kaduppu mundaam
Thiratchiyaai thaditherivu seyalung kaanum
Aramaga vadivayir ukallu poam
Aasanadhaan migasurungi thinavu mundam
Kuramaga kuthikolla raththapee rirangum
Koosatha iraichalmiga veppa mundaam
Maramaaga manjalmulai polaezhumbum
Malandheeyu mulaimoola vanmai thaanay

- Anal pain
- The anus get hardened and burning sensation occurs
- Bleeding
- Belching
- Constipation
- Pile mass may look like turmeric buds

## **Sentinel Pile**



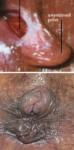

- Chronic anal fissures are also often accompanied by an external skin tag (sentinel pile) at the distal end of the fissure and a hypertrophied anal papilla at the proximal end.
- Severe tearing pain with the passage of faeces often with a small amount of bright red blood with the stool.
- Constipation.<sup>5</sup>

# 4. Sittru Moolam (Figure 4)

Vanmaiyaa udamberiyum mayakka maagum Vayiruthaan palapalannum valuvaai kuttrum Inmayaai kurukurendaray iraichalaagum Isivudanay porumalaayi laippu maagum Thinmayaai siththumoolai pala vundaagum Thegamengum veluppaagum seyalung kaanum Venmaiyaai veuthumay pasiyirathau Meni kannunj sittru mulai midukkundha thaanay

- Giddiness
- The skin of the abdomen look shining, tender and borborygmi.
- · Abdominal distension
- Weight loss
- Pallor of the body
- Small masses will appears
- Loss of appetite
- General weakness

# Adenomatous Colorectal Polyps

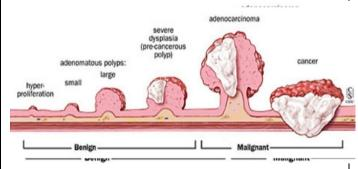

- Polyps are usually asymptomatic but may ulcerate and bleed, cause abdominal pain, and, when very large, produce intestinal obstruction.
- Adenomatous polyps are common
- colorectal cancers arise from adenomas.<sup>6</sup>

# 5. Varal Moolam (Figure 5)

Midukkaga malaththaiyay yirukki kollum Miguvaaga rathamathu thuliyaai vizhum Adukkaga sadamularthi yazhal kazhikkum Aanmaaithaan migapesi sandai kollum Udukkaga ullirukku muaigal thaanum Oruvarkku theriyaathu odikki vaikkum Thidukkaga naal thanilay pelan kuraikkum Seyalazhikkum varalmooa sethi thanay.

- Constipation
- Bleeding per rectum
- Increased body temperature
- Anger speech
- Invisible mass present in rectum
- Body strength will gradually come down.

## **Colorectal Non- Neoplastic Polyps**

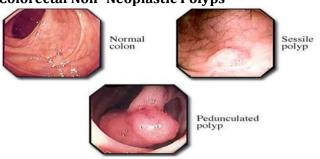

- Hyperplastic polyps are the most common nonneoplastic polyp in the colon. They are small nodules or polypoid lesions composed of normal cellular components
- Bleeding per rectum
- Constipation
- Polyps are categorized as sessile if the base is attached to the colon wall, or pedunculated if a mucosal stalk is interposed between the polyp and the wall.<sup>6</sup>

# 6. Ratha Moolam (Figure 6)

Sethiyaai thopputhanil valiththu nondhu
Sirukathir porpeerittu ratham veezhum
Maethiyaai menivattri veluththu pogum
Miga kaikaalsanthumay sobaiyaagum
Maathiyaai marpiakkundh thalaini vundaam
Mayakkndhaan miguthiyaai thali podum
Naathiyaai kannirandu manjal polaam
Naliyum ratha moolaththin nanbuthaanay.

- Pain in umbilical region
- Pallor of the body
- Edema of both upper limb and lower limbs
- Chest pain
- Headache
- Giddiness
- Yellowish discoloration of eyes

# **Internal Haemorrhoids 1st Degree (Bleeding Piles)**

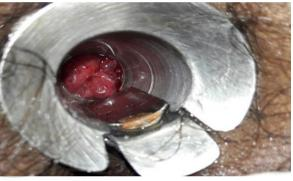

- The most common presentation of internal hemorrhoids is rectal bleeding during defecation.
- Patients with acutely thrombosed or strangulated internal hemorrhoids usually present with severely painful.<sup>7</sup>

# 7. Seezh Moolam (Figure 7)

Nanbaaga kuthangkaduththu erippu thondrum
Naatriyay seeyodu thaneer kaanum
Manpaaga maamisangal karaindhu kondu
Vadivamellam veluthunmay manjaalagum
Menbaaga mevumvaa neera thaagum
Midukkana nadaikuraiyu melivu maagum
Thinbaaga siruneer thaan manjlikkum
Seemoola thannudaiya saethi yaamay.

- Burning sensation in anal region
- Purulent mucous discharge
- Skin becomes pale and yellow
- Yellowish discoloration of urine

#### Kaposis Sarcoma

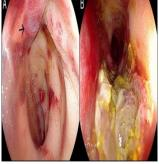

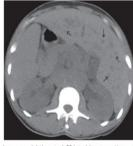

.

- Severe rectal pain
- Bloody mucous discharge per-rectum
- Rectal mucosa with hemorrhagic nodules and a necrotic ulcer in the rectum
- Jaundice hypo attenuated lesions in the liver, along with worsening lymphadenopathy.8

#### 8. Aazhi Moolam (Figure 8)

Saethiyai neenda valli kizhangu polath
Thimirthumay yegamulai yaaga kkaanum
Neethiyaai neerodung seeyumi raththam
Niranirai yaayiththondri yaemalamung chikkum
Kaathiyaai kaarangall yaetridathu
Kadiya balaveenamaandh thegandh thaanum
Aadhiyaam asaththathanai poruthuk kollum
Aazhimoo laththinida aanmai thaanay

- Pile mass is like sweet potato
- Watery, bloody and pus discharge
- Constipation
- Generalized weakness
- Death will happen after a long time

## **Strangulated Haemorrhoids**

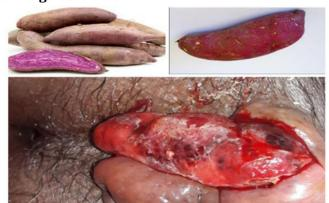

- Acute prolapse, where the haemorrhoidal mass becomes trapped by the sphincter outside the anus, can lead to obstruction of venous return, oedema and strangulation.
- Constipation
- If untreated, this can be severely incapacitating for several weeks.9

## 9. Thamaraga Moolam (Figure 9)

Moolamaam pavaththil ulakkai poon pol
Muthirntha thaamarai poo polalarnthirukkum
Noolamaam norukkaa malamumg kaanum
Nunukaeri yiraththa modu thinavundam
Vaalamai vayirirainthu neerai poogum
Vayiroothi pasiyilla mandhang kaanum
Thaalamaa maelmoochai asathi undaam
Thamaragama moolathin thanmai thaanay.
A pile mass is like plunger and lotus flower

- bleeding and itching in anal region
- Watery stools
- Loss of appetite with indigestion
- Tiredness

# **Internal Haemorrhoids 4th Degree**

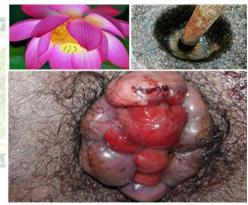

- Hemorrhoids cannot be reduced. They are permanently prolapsed
- bleeding during /after defecation
- pain
- prolapse
- Itching and peri-anal soiling.10

# 10. Vaatha Moolam (Figure 10)

Thanmai kovaipazham kudham sivappu
Thanil adappam poo pola mulai valarnthu
Kanmai karuppaai miruthuvaai irukum
Kadppodu thinavu kuttral thimirthalagum
Vanmai mayir thaan mulaithu malang chikki kendru
Magathaga karuththu meththa thirandu kaanum
Venmai vayirvitumay kudalul valiyaagum
Mikka thalaivali vaatha moolamaamay"

- Pile mass is like almond flower and red ivy gourd fruit in colour
- Inflammation of the anus, Pain in anus
- Itching, Retention of faces
- constipation, Headache

#### Interno-External Hemorrhoids

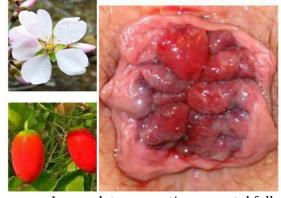

- Incomplete evacuation or rectal fullness
- Defecation of hard fecal material.<sup>11</sup>

# 11. Pitha Moolam (Figure 11)

Thalaivalithaan migavundaam paruthi kottai Thanpolu nerpolum mulaiyundaagum Malaivaliyaai malanjikki urundu rundu Maavundai thirithiriyaayi rathang seeyaai Kulavaliyaayi kuthang kaduththu erivu maagi Koochamaai thaaga modu viyarvai yaagum Thalaivaiya yaththuyakumamai koba maagum Sorpala veenamumpitha moola maamay

- Pile mass present like a cotton seed and paddy
- Constipation and stools passed like flour ball with blood and pus.
- Inflammation and burning sensation in anus
- Thirst
- Perspiration

## **Prolapsed Haemorrhoids**



- Patients frequently complain of bleeding with or without defecation, a swelling, mild discomfort or irritation.
- Other symptoms may include soilage or mucous discharge.
- pruritis, and a sense of incomplete evacuation. 12

## 12. Silaethuma Moolam (Figure 12)

Eenamang kuthaththil vellai yaagum Yendhnaerathi navathiga merivu maagum Kaanamang kaduppudanay seeyundh thaneer Kanamana valiyaagi malandha noongumam Thonamaa moothirandhaan soodun daagum Sorgunaa paethagamaagundh thaathu nasht Paanamam paanduvudu arusi yaagum Paravu settumamooap paangu thaanay

- Pile mass looks white in colour
- Burning sensation present
- Anal irritation
- Watery and pus discharge
- Painful defecation
- Mood swings
- Oligospermia
- Anaemia
- Tastelessness

## **Anal Warts Condyloma**

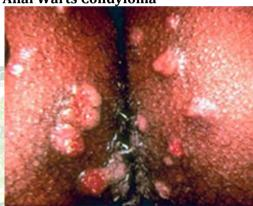

- Itching, and discharge
- The lesions are benign they cause psychological distress and may cause problems in relationships because they are disfiguring and sexually transmitted.<sup>13</sup>

#### 13. Thondha Moolam (Figure 13)

Paangana kudhamirugi kozhi soodu
Padithathupor ranirukkum nadakka votta
Vaangana vayirumeththa porumalagum
Varuthamodu viyarththumay miga nadukkum
Thaangana thavithumay thaaga maagum
Thariyaamal vayiruvum bethi yaagum
Theengana sedamattai porsurukuum
Thidikumay thondhamendra moolandhaanay.

- Pile mass is like cocks comb
- Difficulty in walking
- Increased sweat and tremor
- Increased thirst
- Dairrhoea
- Weight loss(Body will shrink like leech)

#### **Rectal Cancer**



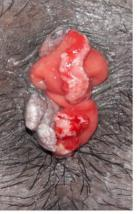

- IBD are highly encouraged to be screened for colorectal cancer on a more frequent basis.
- Abdominal pain can occur
- change in bowel habit.14

## 14. Vinai Moolam (Figure 14)

Thidikittu soruseriyamai yaagum
Theebanathaa nilamarpi lithae kaagum
Adukitta adivayitrir kuttra lundaam
Aangara kobamodu maamung kattum
Kadukitta kaikaalu mochalagum
Kanamaaga vayir iraindhu kaandha lundaagum
Vedukittu narmbella misivu maagum
Migakadukkum vinaimoola vibarandhaanay.

- Sudden shock
- Indigestion
- Belching
- Abdominal pricking pain
- Constipation
- General weakness

# Irritable Bowel Syndrome

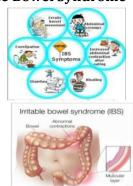

- Colicky or cramping is felt in the lower abdomen
- Abdominal boating
- Constipation and tend to pass infrequent pellety stools
- Chronic fatigue syndrome.15

# 15. Mega Moolam (Figure 15)

Vinaiyaaga lingathil vellai yootrum
Meththavaai kuthathannir uthirang saaikkum
Sanaiyaaga sathamaai kazhichalaagum
Thaakkana siruneeru mericha laagum
Panaiyaaga padukung kaal thalaivalikum
Barama udamberikkum thirundaagum
Munaiyaaga moothirandhaan madhuramaagum
Moorkkamana megamendra moolandh thaanay.

- Discharge from genital
- Bleeding per anus
- Diarrhoea, Burning micturition
- Sweet taste present in urine

#### **Gonococcal Proctitis**

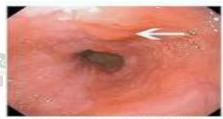

Gonococcal proctitis

- The higher incidence in male reflects ano receptive transmission.
- Rectal inflammation
- Viscous yellow muco purulent anal discharge.
- Rectal bleeding.<sup>16</sup>

#### 16. Powthira Moolam (Figure 16)

Moorkamai powthirathir katti yaagi
Moothiranthaan adikadikku aruvalagum
Kaarththamaang kaalkaiyung kanappu maagum
Kanakanakung kuthangkuying saavar sodu
Poorkamaam poopola mulaigal kaanum
Porung kovaipazham pola sivappu maagum
Paarkamang kaarandhaan podath theerum
Powthirama moolathin panbu thaanay.

- Perianal abscess will develop
- Frequent urination
- A masses looks like mango flower, and cock comb, red ivy gourd fruit colour.
- *Kaaram* application will be the cure this condition

#### **Anal Fistula**

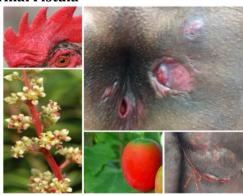

Occurrence of

- Skin irritation around the anus
- Throbbing, constant pain that may be worse when sit down, move around, have a bowel movement or cough
- A discharge of pus or blood when having a bowel movement (rectal bleeding).<sup>17</sup>

# 17. Kirandhi Moolam (Figure 17)

Panbuthaan lingaththir punnundaagum
Baaramaik kaalkaiyung kaduppu mundaam
Gunpathaak kuthathukkul virana maagi
Kodi kodiyaayi mulaiyundaagi seeyum raththam
Thanbuthaan thaneerum perugavundaam
Thanalpola erivodu kaduppu maagum
Kenbuthaan kettiyaai malam varandu
Keetraga vediththrangu kirandhi mooolam

- Ulcer on penis
- Continuous chain like lesion
- Purulent and Bloody discharge
- Constipation
- Burning sensation in anal region

#### Lymphogranuloma Venereum

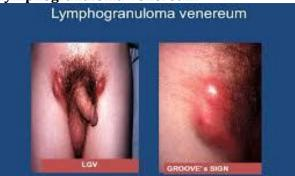

- Ulcer on penis
- Fluctuant and suppurative lymph nodes then develop, causing the classic "bubo" of LGV. These "buboes" may rupture in one-third of patients, which may lead to sinus tract formation
- Patients had gastrointestinal symptoms (eg, bloody proctitis with a purulent or mucous anal discharge and constipation).<sup>18</sup>

## 18. Kutha Moolam (Figure 18)

Erangumay moongilida kuruththu pola
Izhuththumay thalidilo vullay pogum
Pirangumay seeyodu ratham paayum
Perugiyaay vayiru meththa kanaththu kollum
Arangumay kaalkaiyum thaippu maagum
Adikadikku naavarandu thaneerthedum
Kurangumay migavalikkung kobamundaagum
Kodiyakutha moolaththin gunama thaamay.

- Pile mass is like bamboo shoot
- Pile mass reduce manually
- Mucous and bloody discharge
- Emotional status-Get anger soon

# **Rectal Prolapse**

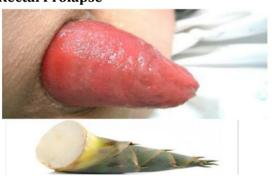

- Patients with prolapse most frequently complain of protrusion of the rectum during defecation. This may reduce spontaneously or require manual reduction.
- Less frequent presenting symptoms include bleeding, pain, mucous discharge, and pruritus.
- Clinical factors associated with prolapse include straining at bowel movements, neurologic diseases and mental illness.<sup>19</sup>

## 19. Pura Moolam (Figure 19)

Gunamathaa yennaipor ranneer polum Kootrana kaduppodu seeyu mundaam Thinamathaai thinavedukkundh thirpundaagum Siru sirangaai melelaang soriyu maagum Panamathaaya sanaththir paguppu pola Paangaga vithanamai padukai kooda Pinamathaai mugamelam vaatamundaam Paerana puramoola puthumai thanay

- Oily, and watery discharge through anus
- Anal itching
- Small itchy lesion all over the body
- Unable to lie down

## **Perianal Paget's Disease**

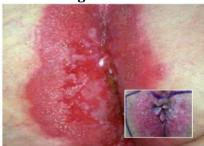

- Histologically, PPD is characterized by large vacuolated cells with mucin content, called Paget cells.<sup>18</sup>
- Clinical presentation of PPD is an erythematous plaque with squamous areas.
- Anal itch.<sup>20</sup>

#### 20. Surukku Moolam (Figure 20)

Puthumaiyaa yaasanaththai surukkik kondu Perungkudalil valiyoodu porumalaagum Kathumayaaai kudhandh thannir radippun daagum Kazhalumay thaneerum rathandhthaanum Vethumayaai vevvanalpo lazhandru kaanum Vettrudambaai thaanveluththu verippundaagum Padhumaipol thegamengum savu kodap Panbaana surukkendra moolandh thaanay.

- Tightening of anal orifice
- Abdominal distension
- Watery and bloody diarrhoea
- Paleness of the skin

# **Anal Stenosis**

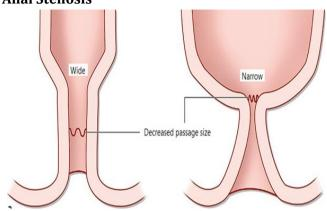

- Anal stenosis may follow almost any condition that causes scarring of the anoderm.
- Inflammatory bowel diseases may cause anal stenosis, particularly Crohn's disease. These stenoses are characterized by a transmural scarred inflammatory process.<sup>21</sup>

## 21. Savvu Moolam (Figure 21)

Surukkiyay mudhuguthandi lurpavaththu Thoppuilay thaamaraipoo pola malrnthu Arukkiyay kuttrila kaara maaki Adivayitrir lngumay moola rogam Sorukkiyay savvupola sanathiay Suttriyay nindruthaan seeyundh thaneer Parukkiyay kasivaagu mendhnae randhaan Panbaana savvaagu moolandh thaanay.

- Pain starts in low back and it radiates to lower abdomen
- A membranous like structure in anus
- Pus and purulent discharge

### **Perianal Tuberculosis**

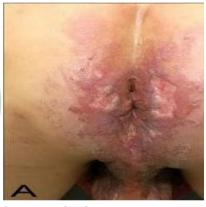

- Anal pain or discharge
- Perineal ulcerations
- Bacilli invasion of the intestinal wall
- Generalized abdominal tenderness<sup>22</sup>

#### **CONCLUSION**

From the above comparative analysis, it is clear that the literatures of saint Yugi about the etiology signs and Symptoms, appearance of pile mass in Eruvaimulainoi (ano-rectal diseases) closely correlates with that the modern medical literatures. The signs and symptoms of the medical conditions mentioned in modern literature have already been scientifically validated. Therefore the saint Yugi's etiology, signs and symptoms appearance of pile mass in Eruvaimulainoi (an ano rectal disease) following the close lines of modern medical literature automatically stands validated. So it is need of the hour to focus n screening and diagnosing various types of Eruvaimulainoi (ano rectal diseases) mentioned by saint Yugi with respect to modern

science to reach out various Siddha treatment strategies in successful manner.

#### REFERENCES

- 1. Dr.Ka.Anbarasu. B.S.M.S., Yugi sindhamani- 800, 2nd edition Indian medicine and homeopathy, 2005 pg no-208-218
- 2. Stanley Davidson, Christopher Haslett et al, Davidson's principles and practice of medicine, 19th edition, page no:817-819
- 3. Janicke DM, Pundt MR, Ano rectal disorders, Emergency Medicines Clinics of North America, 1996 Nov;14(4):757-88,PMID: 8921768
- 4. A Hardy, CRG Cohen, The acute management of haemorrhoids, Ann R Coll Surg Engl 2014; 96: 508-511

- 5. Steven Schlichtemeier, Alexander Engel, Anal fissure, Aust Prescr. 2016 Feb; 39(1): 14-17., PMID: 27041801
- 6. Mohammad Javad Eshghi, Reza Fatemi, A retrospective study of patients with colorectal polyps, Gastroenterology and Hepatology From Bed to Bench 2011; 4(1): 17-22, PMID: 24834150
- 7. Varut Lohsiriwat, Treatment of hemorrhoids: A coloproctologist's view, World J Gastroenterol. 2015 Aug 21; 21(31): 9245–9252
- 8. Anand Kumar, Deborah Nautsch, Kaposi's Sarcoma of the Rectum in a Homosexual Male with HIV-AIDS, ACG Case Reports Journal / Volume 3 / Issue 4
- 9. A Hardy, CRG Cohen, The acute management of haemorrhoids, Ann R Coll Surg Engl 2014; 96: 508–511
- 10. S.P. Agbo, Surgical Management of Hemorrhoids, J Surg Tech Case Rep. 2011 Jul-Dec; 3(2): 68–75
- 11. Varut Lohsiriwat, Hemorrhoids: From basic pathophysiology to clinical Management, World J Gastroenterol 2012 May 7; 18(17): 2009-2017
- 12. Varut Lohsiriwat, Hemorrhoids: From basic pathophysiology to clinical Management, World J Gastroenterol 2012 May 7; 18(17): 2009-2017
- 13. McCutcheon T1, Anal condyloma acuminatum, Gastroenterol Nurs. 2009 Sep-Oct;32(5):342-9
- 14. Fatima A. Haggar, M.P.H. and Robin P. Boushey, M.D., Ph.D. Colorectal Cancer Epidemiology: Incidence, Mortality, Survival, and Risk Factors,

- Clin Colon Rectal Surg. 2009 Nov; 22(4): 191–197. PMID: 21037809
- 15. Stanley Davidson, Christopher Haslett, et al, Davidson's prinicples and practice of medicine, 19th edition, pg no:812-813
- 16. John D corson, Robin CN williamson, Surgery, Gastrointestinal surgery, pg no:21.24
- 17. Limura E, Giordano P. Modern management of anal fistula. world J Gasteroenterrol.2015 jan 7;21(1):12-20
- 18. Romana Ceovic, Sandra Jerkovic Gulin, Lymphogranuloma venereum: diagnostic and treatment challenges Infection and Drug Resistance 2015:8 39–47
- 19. Kerry Hammond, MD, David E. Beck, MD., et.al, Rectal Prolapse: A 10-Year ExperienceThe Ochsner Journal, Volume 7, Number 1, Spring 2007, PMID: 21603476
- 20. Giuseppe Carbotta, Pierluca Sallustio.,et al., Perineal Paget's disease: A rare disorder and review of literature, Annals of Medicine and Surgery 9 (2016) 50-52
- 21. Giuseppe Brisinda, Serafino Vanella, et al., Surgical treatment of anal stenosis, World J Gastroenterol 2009 April 28; 15(16): 1921-1928
- 22. K. Ibn Majdoub Hassani, S. Ait Laalim, et al., Perianal Tuberculosis: A Case Report and a Review of the Literature, Case Reports in Infectious Diseases, Volume 2012, Article ID 852763

#### Cite this article as:

A.Aishwarya, T.Lakshmi Kantham, K.Manikavasakam, V.Banumathi. A Scientific Review of Moolam (Ano Rectal Diseases)-Yugi's Version. International Journal of Ayurveda and Pharma Research. 2018;6(3):37-46.

Conflict of interest: None Declared

## \*Address for correspondence Dr A.Aishwarya

PG Scholar,

Department of Maruthuvam, National Institute of Siddha, Tambaram Sanatoruim, Chennai, Tamil Nadu, India.

Email:

draishwarvabalan6@gmail.com

Disclaimer: IJAPR is solely owned by Mahadev Publications - dedicated to publish quality research, while every effort has been taken to verify the accuracy of the content published in our Journal. IJAPR cannot accept any responsibility or liability for the articles content which are published. The views expressed in articles by our contributing authors are not necessarily those of IJAPR editor or editorial board members.