



Case Study

EFFECT OF DHANWANTHARAM TAILA UTTARAVASTHI AND GUGGULUPANCHAPALA CHOORNA IN **BILATERAL TUBAL BLOCK: A CASE STUDY**

Anila.M¹, Sivapriya.G^{2*}

¹Assistant Professor, *²PG Scholar, Department of Prasutitantra and Streeroga, Government Ayurveda College, Thiruvananthapuram, Kerala, India.

Article info

Article History:

Received: 13-02-2023 Revised: 09-03-2023 Accepted: 20-03-2023

KEYWORDS:

Tubal block, Pelvic inflammatory disease, Paripluta, Uttaravasthi. Dhanwantharam tailam.

ABSTRACT

The prevalence of tubal factor infertility is higher in India due to higher rates of unrecognized PID (pelvic Inflammatory Disease). The risk of PID leading to scarring, adhesions, and partial or total obstruction of fallopian tubes necessities an aggressive approach to managing PID. PID has features similar to Yoniroga paripluta caused by Vata pitta dusti. In this case study, the patient experienced thick yellowish-white mucoid vaginal discharge while also suffering from recurrent UTIs for six months. She was diagnosed with bilateral tubal block and had a one-year history of infertility. The line of treatment was to normalize Vata-pitta dosha, as Paripluta was the root cause of tubal blockage here. Here the aim was to alleviate vitiated Vata pitta dosha and achieve Artava vaha sroto sodhana. Srotorodha in the Artava vaha srotas were eliminated by proper Sodhana, Shamana, and Sthanika chikitsa. Uttara vasthi effectively removes tubal block as it can deliver medicines close to the fallopian tube. Uttara vasthi with Dhanwantharam tailam can relieve abnormalities of the fallopian tube generated by Rooksha, Daruna, and Khara guna of Vata. All this management not only helps to get tube patency but also restores its normal physiological function. After receiving treatment for six months, the patient came with a normal Hysterosalpingography (HSG) report and reported symptomatic improvement.

INTRODUCTION

The fallopian tube plays an important role in the mechanical transport and physiological sustenance of gametes and early conceptus. Complex and coordinated neuromuscular activity, cilia action, and endocrine secretions are required for successful tubal function. The tubal disease includes tubal obstruction. narrowing, and dilation, as well as conditions that alter tubal functions due to changes in the tubal mucosal lining, muscular wall, or any pathology present external to the tube. Tubal disease with blockages can involve the proximal part, the mid part, or the distal part. The tubal factor is reported to account for 25-35% of subfertility in the western medical literature, but the prevalence appears to be higher in India due to higher rates of unrecognized pelvic inflammatory disease (PID).

Access this article online	
Quick Response Code	
回数线回	https://doi.org/10.4707
	Published by Mahadev publication licensed Commons Attribu ShareAlike 4.0 Internation

tps://doi.org/10.47070/ijapr.v11i3.2745

iblished by Mahadev Publications (Regd.) ablication licensed under a Creative mmons Attribution-NonCommercialareAlike 4.0 International (CC BY-NC-SA 4.0)

PID may be responsible for more than 50 % of causes of tubal factor infertility. PID can damage the tube at multiple sites and also predispose to ectopic pregnancy¹.PID is a spectrum of upper genital tract infections that includes endometritis, salpingitis, tubo ovarian abscess, and pelvic peritonitis. PID is caused by the ascending spread of microorganisms, mostly Neisseria gonorrhea or Chlamydia trachomatis, from the vagina and/or endocervix to the endometrium, fallopian tubes, or adjacent structures. PID presents with lower abdominal pain, vaginal discharge, fever, burning with urination, dyspareunia, or irregular menstruation. Acute salpingitis is the most important component of the PID spectrum because of its impact on future infertility². It is associated with major longterm sequelae, including tubal factor infertility, ectopic pregnancy, and chronic pelvic pain. Modern medical treatment for PID are antibiotics, NSAIDS, and antimicrobials. They cause dizziness, drowsiness, headache as well as gastrointestinal upset.3

Inflammation, or paka, is the intrinsic karma of pitta; hence according to Ayurveda, pitta is involved in the pathophysiology of inflammation. Hence, PID can be correlated to pitta pradhana yonivyapad. More

convergence with PID is shown by *Paripluta Yonivyapad*. Inflammatory symptoms such as redness, a localized increase in temperature, and congestive changes of the cervix or vaginal canal mentioned in the context of *Paripluta yonivyapad* can be linked to symptoms of PID. These symptoms include *Daaha, Shoona, Shroni Vankshana Prushta vedana* (low back pain), vasthi and kukshi gurutwa (heaviness of the lower abdomen), *Gramyadharme ruja* (dyspareunia), Yonisrava (copious vaginal/cervical discharges due to inflammation and infection of lower genital tract). *Sparshaakshamatwa* can be correlated to lower abdominal tenderness, cervical motion tenderness, adnexal or forneceal tenderness or uterine tenderness which can be elicited in PID.⁴

Charaka⁵ and Vagbhata⁶ have considered infertility as a complication of all the Yonivyapad. Infertility due to tubal factors can be considered as a complication of Paripluta Yonivyapad, i.e., infection of the upper genital tract. The most important feature of Paripluta is dyspareunia, which is also a peculiar feature of salpingitis, and tubal blockage is the most common complication of salpingitis⁷. Owing to the deep-rooted nature of the disease and high recurrence rate, Samanya chikitsa of Yonivyapad, like Sodhana, Samana, and Sthanika chikitsa is to be adopted. The main aim of treatment is Vatapitta samana, Vedana sthapana, Yonishodana and Vranaropana.

MATERIALS AND METHODS

A female subject of 21 years age, residing in Trivandrum, Kerala, attended the outpatient Department of Prasutitantra and Streeroga, Government Avurveda College. W&C hospital. Thiruvananthapuram complaints poojappura vellowish white thick mucoid discharge per vagina, itching over the inner thigh and vulvar area and recurrent UTI since six months.

At 19 years of age, she married a nonconsaguiness man of 31 years in 2019. After two months of marriage, UPT tested weakly positive, but spontaneous abortion occurred. Even after one year of unprotected intercourse, she didn't conceive. Hence in 2020, they consulted a gynecologist. On HSG (Hysterosalpingography), bilateral cornual block was detected. The doctor suggested laparoscopic surgery, and they were reluctant to do the same. So they prefer to follow Ayurvedic management for this condition.

Menstrual History

Menarche: 13 yrs. Irregular cycle Interval: 35-40 days Duration: 3 days

Amount: moderate bleeding No of pads: 2 pads/day

Dysmenorrhea: D1 (Lower abdominal pain)

P/V Discharge

Thick yellowish white discharge per vagina Itching: present Foul smell-nil

Obstetrical History

 $P_0L_0A_1$

Abortion-Spontaneous abortion at 6weeks

Marital History - Divorcee

Sexual History

Male partner-Multiple sexual partners Dyspareunia- Deep-positive PCB-Nil

Personal History

Bowel: Irregular bowel
Bladder: H/o recurrent UTI
Burning Micturition

Incomplete evacuation of bladder

Appetite: Reduced Sleep: Normal Allergy: Dust Food: Mixed

Psychological Status

Mental Trauma from husband

Stress-positive

No other major medical and surgical history was

Gynecological Examination

Inspection

White thick mucoid discharge present externally. Mild Cystocele present.

External Genitalia: Normal

Per Speculum Examination

Cervix- Mid position, unhealthy

Cervicitis ++
Erosion ++

Discharge ++- Yellowish white thick mucoid

discharge from External Os

Vagina: Profuse discharge from vaginal walls

Bimanual Examination

Anti-verted Uterus, deep cervix

Cervical Motion Tenderness – Positive, Fornices

Free

Bilateral Iliac Fossa Tenderness- Positive.

Investigations

Blood Routine: Within Normal Limits

Urine Routine

Albumin- Trace Sugar- Nil EPC- 6-8/HPF

PC- 3-5/HPF RBC-2-4/HPF

HSG - Consistent with Bilateral Cornual Block.

(Reports are attached below)

Figure 1: HSG report of patient on 9/7/2021. Features are consistent with bilateral corneal block.

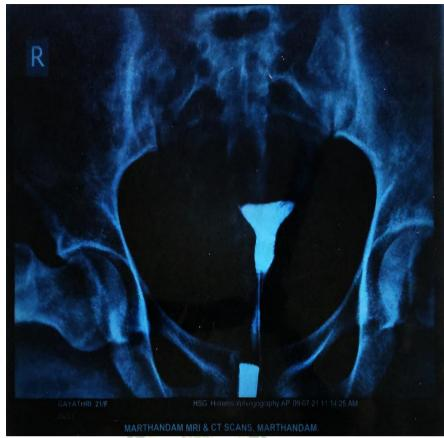

Figure 2: HSG report shows no contrast material seen filling the bilateral fallopian tubes. Contrast seen filling till the uterine cornua towards both sides. No definite spill is seen in to the peritoneal cavity.

From Ayurvedic perspective this condition can be better compared with *Artava-Bija vaha sroto rodha* (Sanga) developed as a complication of not properly treated *Paripluta Yonivyapad* and following treatment protocol were adopted.

Table 1: Shodhana Chikitsa

Date	Medicine	Dose	Duration
11/12/21	Vaishwanara Choornam	5g twice daily before food	7 Days
	Choorna pinda swedam with Kolakulathadi choornam		
18/12/21	Snehapanam with Maha Kalyanaka ghrtam	Starting from 20ml up to 175ml	7 Days
25/12/21	Abyanga and Ooshma sweda with Dhanwantharam tailam		3 Days
26/12/21	Virechana with Nirgundi Erandam	20 ml	1 Day
28/12/21	Yogavasthi -Kasayavasthi with Gandharvahasthadi kashaya -Snehavasthi with Pippalyadi Anuvasana tailam		8 Days

Table 2: Shamana Chikitsa

Drug	Dosage
Bruhathyadi kashayam	48ml twice daily (before food)
Guggulupanchapala Choornam	5gm twice daily with honey (after food)
Chandraprabha Vati	2 tablets twice daily (after food)

Table 3: Sthanika Chikitsa

	Medicine	Duration
Yoni kshalanam	Pancha thiktham Kashayam	7 Days
Yoni pichu	Dhanwantharam tailam	3 Days
Uthara Vasthi	Dhanwantharam Tailam	5 Days

Follow-Up Medicines

- 1. *Guggulupanchapala choornam* 5gm twice daily with honey after food.
- 2. Gokshura Punarnavadi Gulika-2 tab thrice daily after food
- 3. Valiya Madhusnuhi rasayanam- 5gm bedtime
- 4. V-Gel External application.

Follow up medicines given for 3 months.

RESULTS

In the follow up HSG, there were no obvious abnormalities or uterine filling defects. The tubes are not abnormally dilated, and the spilling of contrast onto both sides confirms the patency of tubes. There was a considerable reduction in symptoms like vaginal discharges, lower abdominal pain, as well as significant improvements in per speculum examinations No cervical motion tenderness was present, and cervical erosion was also reduced. The patient's UTI also felt a great deal better. (Results are attached below).

Figure 3: Follow up HSG report (7/5/2022) of patient suggestive of patent bilateral fallopian tube

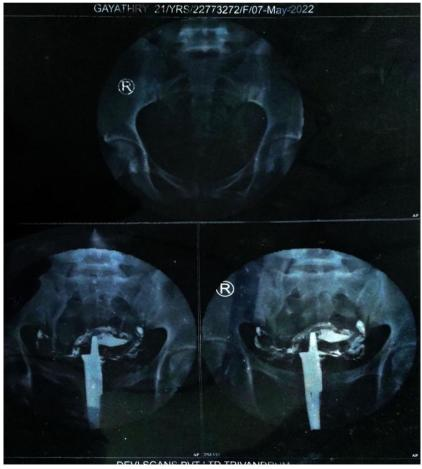

Figure 4: HSG image of patient shows that the tubes are not abnormally dilated, and the spilling of contrast onto both sides confirms the patency of tubes.

DISCUSSION Samprapthy

Vegadharana, mithya ahara (untimely intake of food) mental trauma, stress are the main causes of Vata dusti. Husband having multiple sexual partners, recurrent UTI are the leading cause of ascending

infection through vagina and create inflammatory reaction in the reproductive tract and thus caused *Raktha pitta dusti*. These *Vata pitta dusti nidanas* leads to *Yoniroga paripluta* which was not properly managed promptly. This improperly managed *Yoniroga* lead to

damage and obstruction to the *Artavavaha srotas*. Here the *Vatapitta dusti* leads to *Sopha avastha* in *Yoni* as is evidenced in *Paripluta lakshana "Shoonasparshaasaha yoni"*.

Chikitsa

Treatment aimed at *Vata anulomana, Ama pachana* and *Shothahara*. As *Rasa dhatwagnimandya* and *Amarasa* seems to be central pathological entities involved in PID, *Vaishwanara choorna* was given to achieve *Deepana* and *Pachana* and it also helps in *Anulomana* of *Apana yayu*.

Choorna pinda sweda with *Kolakulathadi choornam* which is *Vata hara* as well as *Kaphamedo hara*, helps to clear *Sroto rodha* to some extent. It improves blood supply and helps to loosen the tight and tense muscles in the pelvic region.

Kalyanaka ghrtam was used for internal Snehapana purpose. Manasika bhavas like Chinta, Bhaya, Shoka involved in this case can lead to vitiation of Doshas and Dhatus. Kalyanaka ghrta mentioned in Unmada chikitsa found to have considerable action on Manasika bhavas. As majority of the drugs possess Ushna veerya, Katuvipaka, Tridosha samaka property, it helps in Artava beeja vaha sroto vishodana. Vrishya and Rasayana properties of this drugs helps in the regeneration of tissues in damaged fallopian tube.

Virechana was done with *Nirgundi erandam*, since it was found to be *Vata kapha samaka*, *Srotosodhana*, *deepana*, *Sukshma*, *Teekshna*, *Ushna veerya* with *Vata anulomana* property.

Vasti was chosen to be the best treatment for Vata. Hence Yogavasthi (combination of decoction enema and unctuous enema). Lekhana, Ushna, Teekshna, Sroto sanga nashaka, Vata anulomana properties of Gandharva hastha kasaya vasthi which leads to detoxification of body, also relieves Artavavaha sroto sodhana.

Sthanika chikitsa: Yonidhavana was done with lukewarm Kwatha of Panchathiktham. It does Vatapitta samana, Kleda shosana, Daha and Srava samana. Yonidhavana was completed with lukewarm Panchathiktham kwatha. It does Srava samana, Kleda shosana, Daha samana, and Vatapitta samana. The

amount of vaginal discharges is reduced due to cleansing effect of *Yoni dhavana* and antiseptic properties of drugs via arteries and the lamina propia. The vaginal canal is well supplied by the arterial and venous plexus, which makes it an ideal route for administering medication. The first uterine pass effect, which refers to the possibility of direct local transfer from the vagina to the uterus, is another factor supporting absorption of drugs⁸.

Uttaravasthi: In this case, intrauterine Uttara vasthi (enema through the vaginal tract) Dhanwantharam taila was chosen. By, it removes tubal blockage bv directly acting on obstruction mechanically. It stimulates the cilia, restoring their normal function. It helps to break tubo-peritoneal adhesions as it has been shown in numerous studies that HSG combined with an oil-based dye can do9. The genito-urinary system is rejuvenated owing to its Rasayana karma. The major component is Bala, and the root of the plant contains ephedrine, which has analgesic and anti-inflammatory properties. Its leaf extract exhibits anti-microbial activity against Candida albicans, enterococcus faecalis, staphylococcus aureus, and pseudomonas aeruginosa. Sarjarasa, Sarala, and Devadaru have antiseptic characteristics that stop the growth of disease-causing organisms. Prapoundarika and Saileyaka have ulcer-healing properties that aid in the repair of the inner lining of the uterus and fallopian tubes. Vacha, Kusta, and Kshara guna possessed by Punarnava aids in the removal of the fibrosed and damaged fallopian tube due to their Lekhana karma. Antioxidant and healing qualities of various ingredients aid in the regeneration of the damaged fallopian tube after the removal of fibrosed tissue. Tila taila is Vrana shodaka, also referred to as Yonishula prashamana and Garbhasaya sodhaka. Its capability to through minute channels easily spread demonstrated by its Vyavayi and Vikashi guna. Thus, it's the greatest way for any drug to enter the tubal cavity and clear tubal blockage. It restores tonic phase uterine contractions of tube and movement of cilia. All of this treatment not only aids in restoring the tubal patency but also its normal physiological function.

Table 4: Samana Chikitsa

Drugs	Mode of Action	
Guggulu pancha pala choornam	The main component of this medicine is <i>Guggulu</i> , which has <i>Lekhaneeya</i> , anti-inflammatory characteristics that aid in the removal of tubal blocks and antioxidant capabilities that aid in tissue regeneration. Moreover, it has qualities like <i>Laghu</i> , <i>Teekshna</i> , <i>Vishadha</i> , <i>Sara</i> , <i>Deepana</i> , <i>Anulomana</i> , and <i>Kapha dourgandya hara</i> .	
Chandra prabha vati	Useful for genitourinary system diseases that are both acute and chronic. Moreover, it aids in returning the <i>Vata</i> and <i>Pitta doshas</i> to normal. It also has anti-inflammatory and analgesic properties.	
Brihatyadi kashayam	Recurrent UTIs can be managed with the aid of diuretic, anti-inflammatory,	

	antispasmodic, demulcent, and laxative characteristics. Effective in treating bacterial
	illnesses including gonorrhoea and chlamydia, work as a natural antibiotic. Its calming
	effects aid to relieve burning micturition.
Valiya madhu snuhi	The excellent antioxidant property of Madhusnuhi and wound healing properties of
rasayanam	Gandhaka bhasma helps in managing Guhya Vrana. It contains Madhu, which forms a
	protective layer across the mucous membrane and reduces inflammation. Moreover, it
	contains drugs, which aid in inhibiting the growth of microorganisms. Rasayana guna
	helps in the regeneration of tissues and prevents from recurrence of the disease.

CONCLUSION

A substantial correlation exists between delayed PID treatment and worse outcomes and longterm problems. PID is a significant clinically unrecognized cause of tubal obstruction. Laparoscopic surgery can clear scar tissue or unclog obstructed channels. However, this procedure is quite expensive and not always effective. Ayurveda treatment modalities adopted in this study is effective, natural, safe, and cost-effective. The root cause for the tubal block, in this case is PID. PID has features similar to *Yoni roga paripluta* which is caused by *Vatapitta* vitiation. Here the aim was to alleviate vitiated *Vatapitta dosha* and also to achieve *Artava vaha sroto sodhana*. Achievement in the current case has produced positive results for future practice.

REFERENCES

- 1. Patil M. Assessing tubal damage. J Hum Reprod Sci. 2009 Jan; 2(1): 2-11. doi: 10.4103/0974-1208.51335. PMID: 19562067; PMCID: PMC2700690.
- Sweet RL. Treatment of acute pelvic inflammatory disease. Infect Dis Obstet Gynecol. 2011; 2011: 561909. doi: 10.1155/2011/561909. Epub 2011 Dec 20. PMID: 22228985; PMCID: PMC3249632.

- 3. BS Sengupta, SK Chattopadhyaya. DC Dutta gynaecology for postgraduates & practitioners; B I Churchill Livingstone Pvt Ltd; 2006. P. 213.
- 4. Ruchita Jagdish shah, Veena G Jawale. Ayurvedic management of PID (Paripluta yonivyapad)-A case study. Paripex. March-2020; 9(3): 82-84
- 5. RK Sharma Bhagvan Dash. Caraka Samhita. Vol 5. Varanasi; Chowkambha Sanskrit series office; 2013. p. 139
- KR Sreekantha Murthy. Astanga Hrdayam. Vol 3. Varanasi; Chowkhamba krishnadas Academy; 2014. P. 139.
- 7. Shukla Upadhyaya K, Karunagoda K, Dei LP. Infertility caused by tubal blockage: An ayurvedic appraisal. Ayu. 2010 Apr; 31(2): 159-66. doi: 10.4103/0974-8520.72378. PMID: 22131704; PMCID: PMC3215358.
- 8. Kale VV, Ubgade A. Vaginal Mucosa A Promising Site for Drug Therapy. J. Pharm. Res. Int. [Internet]. 2013 Aug. 21; 3(4): 983-1000. Available from: https://journaljpri.com/index.php/JPRI/article/view/917
- 9. Alper MM, Gareus PR, Spence JE, Quaringtom AM. Pregnancy rate after HSG in oil and water based contrast media. Obstet gynael. 1986; 68:6-9.

Cite this article as:

Anila.M, Sivapriya.G. Effect of Dhanwantharam Taila Uttaravasthi and Guggulupanchapala Choorna in Bilateral Tubal Block: A Case Study. International Journal of Ayurveda and Pharma Research. 2023;11(3):50-55. https://doi.org/10.47070/ijapr.v11i3.2745

Source of support: Nil, Conflict of interest: None Declared

*Address for correspondence Dr. Sivapriya.G

PG Scholar.

Department of Prasutitantra and Streeroga,

Government Ayurveda College, Thiruvananthapuram, Kerala.

Email: sivapriva.g4@gmail.com

Disclaimer: IJAPR is solely owned by Mahadev Publications - dedicated to publish quality research, while every effort has been taken to verify the accuracy of the content published in our Journal. IJAPR cannot accept any responsibility or liability for the articles content which are published. The views expressed in articles by our contributing authors are not necessarily those of IJAPR editor or editorial board members.